

**CXR (26/5/09)**

RAMATHIBODI HOSPITAL (ROOM6)  
Chest [supine]  
26/5/2552 6:16:08  
090526RD-.CR5059



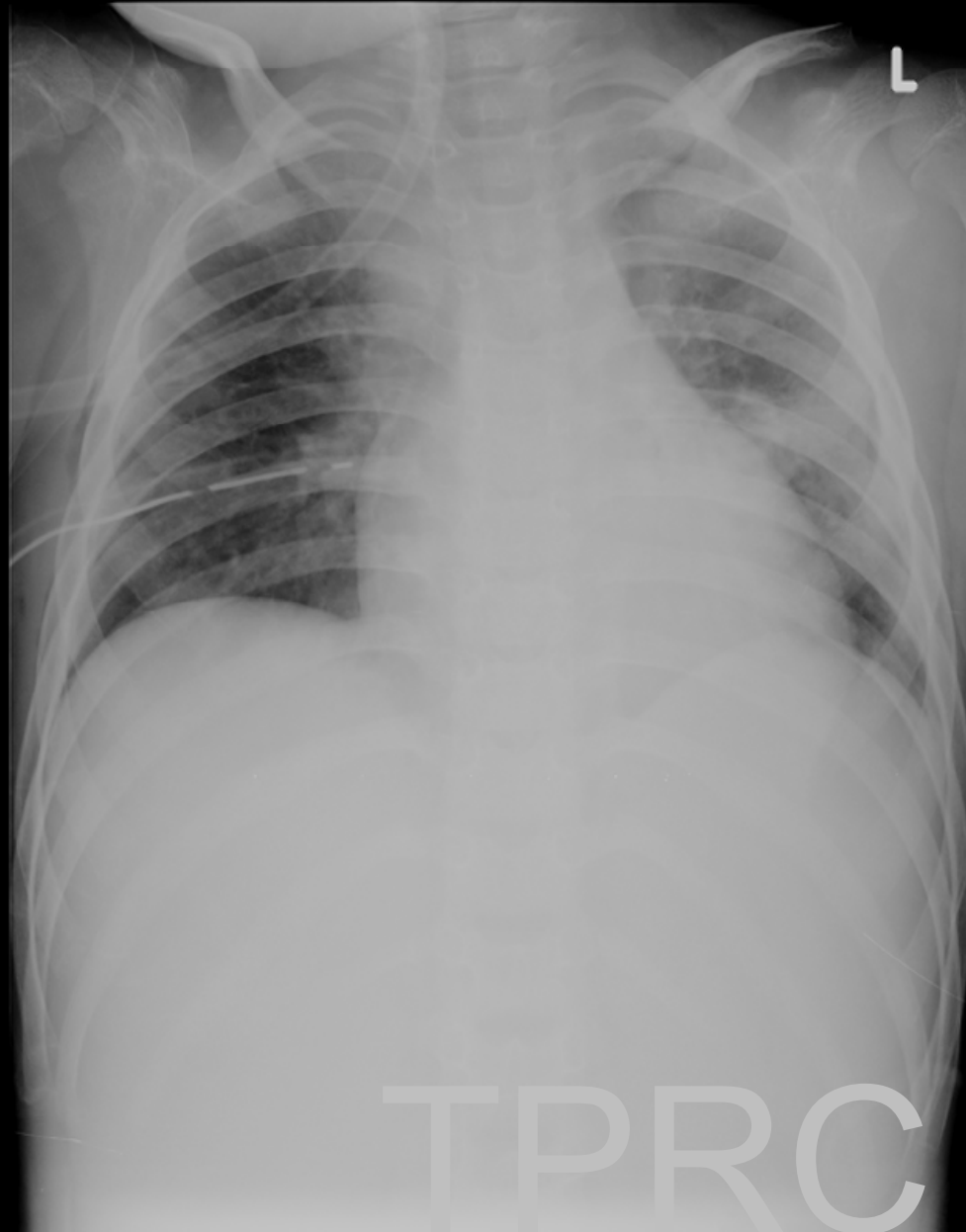

---  
---  
---

TPRC

S: 855  
Z: 1.10  
C: 408  
W: 1024  
Compressed 32:1  
IM: 1001



# Problem list

- **Known case Acute Lymphatic Leukemia (first diagnosis 28 မေ ၁၉၇၅ 2552)**
- **Febrile neutropenia**
- **Invasive Pulmonary Aspergillosis**
- **Right Pneumothorax**
- **Hemoptysis**

# Hospital course

**26/5/09**

- Intubation
- Chest & lung : decreased left breath sound
- Sedation : vecuronium, fentanyl, dormicum
- on ventilator
  - PC mode : PC 15 above PEEP 8 , RR 25, FiO<sub>2</sub>0.6
- Bronchoscope
- Consult CVT for Lobectomy

# Bronchoscopy

- Necrotic tissue and destroyed 3<sup>rd</sup> generation airway at left lingula lobe
- Minimal bloody mucus secretion at superior segment of left upper lobe



# Management

- **Operation time : 5 hours**
- **Procedure :**
  - left posterolateral thoracostomy ,5<sup>th</sup> ICS
  - LUL and superior segment of LLL lobectomy
- **Finding :**
  - Bleeding LUL and multiple subpleural necrotic area of both upper and lower lobes
- **Estimate blood loss :**
  - 500 ml ,bleed per left ICD 50 ml