

Parapneumonic effusion: What's new?

Manutham Manavathongchai MD,MPA

Case

- 1 year old boy referred from private hospital
 - Fever, coughing and dyspnea 5 days
 - On Cefotaxime 2 days changed to Vancomycin + Clarythromycin D3
- PE: T=38.7, RR=60/min, PR= 150/min, BP=85/60 mmHg
 - Decreased BS right side

Fever D5



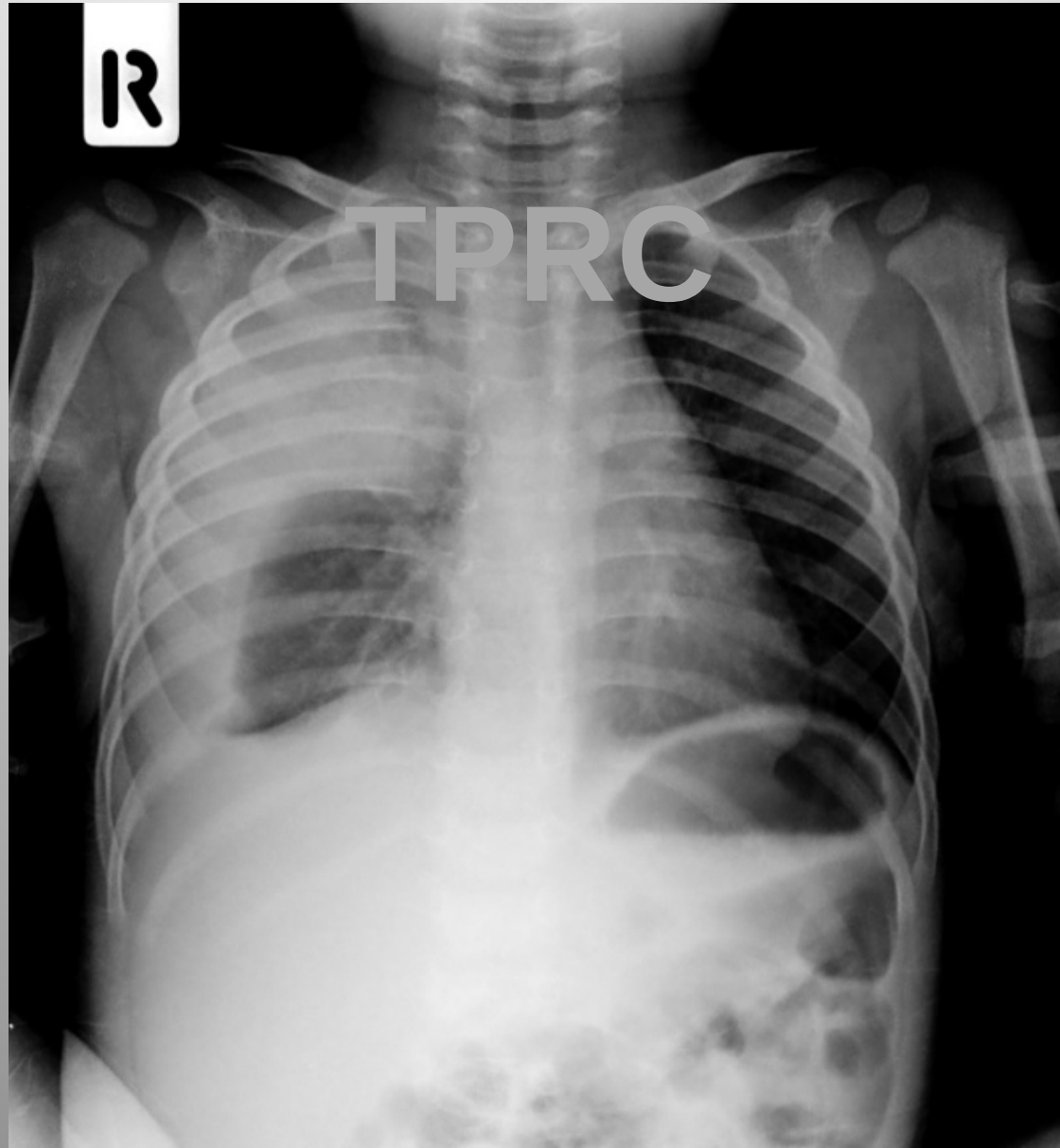

Fever D5 (decubitus)



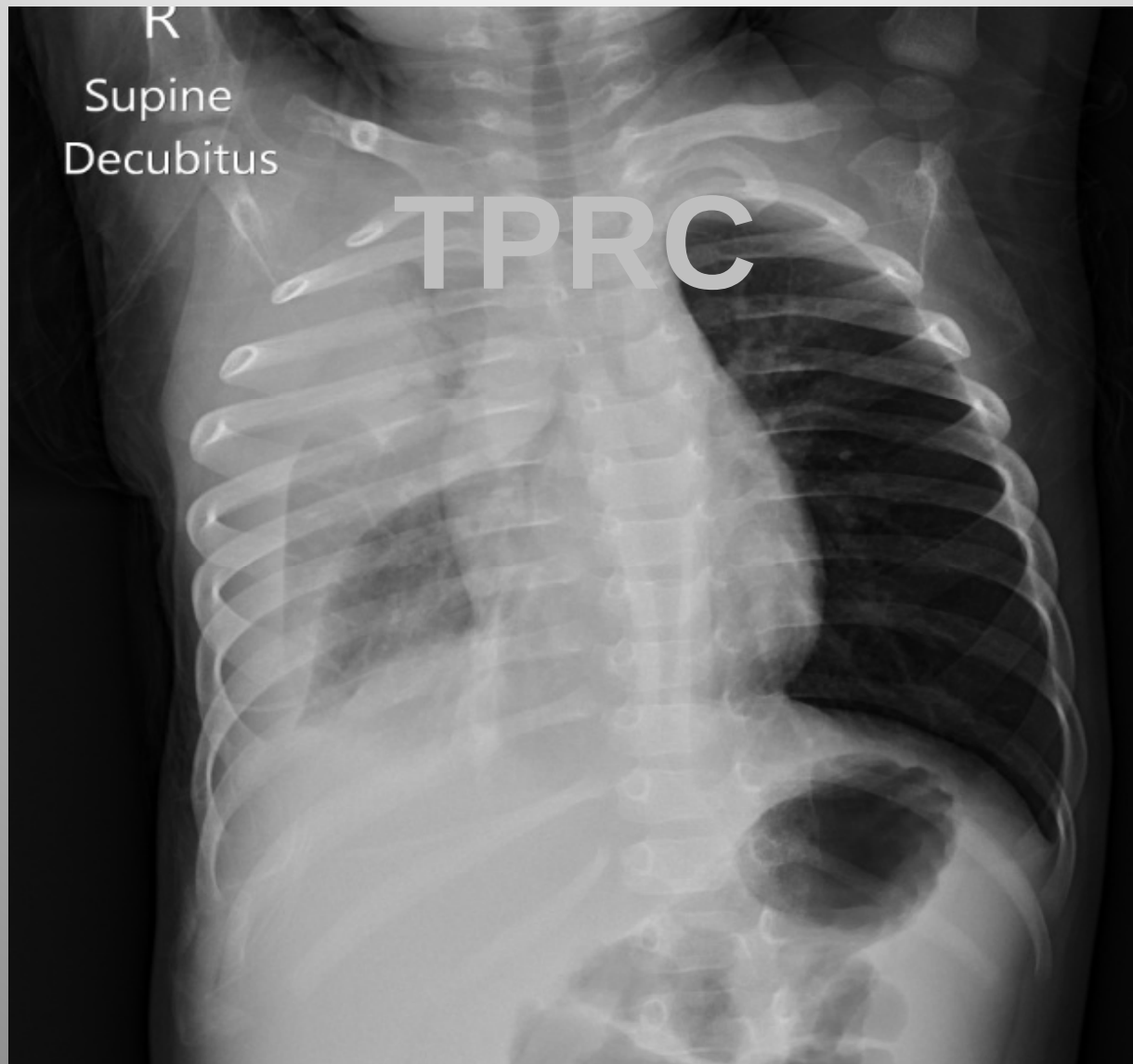

Question 1

- ควรทำ **investigation** อะไรเป็นอันดับแรก
 - A) Repeated CXR
 - B) Ultrasound chest
 - C) CT chest
 - D) Serum mycoplasma titer
 - E) Thoracentesis