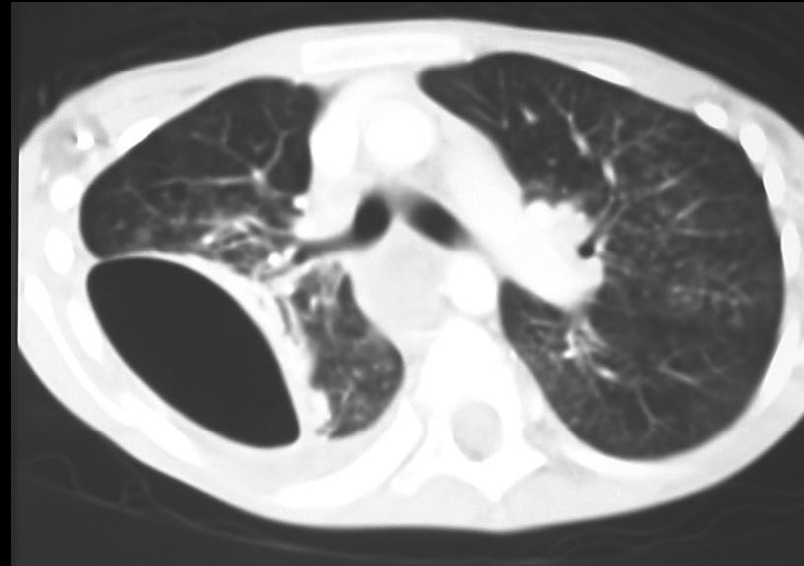




Loculated Pneumothorax

Girl 11 years, post treatment of pneumonia and empyema with clinical improvement