

CXR (26/5/09)

RAMATHIBODI HOSPITAL (ROOM6)
Chest [supine]
26/5/2552 6:16:08
090526RD-.CR5059



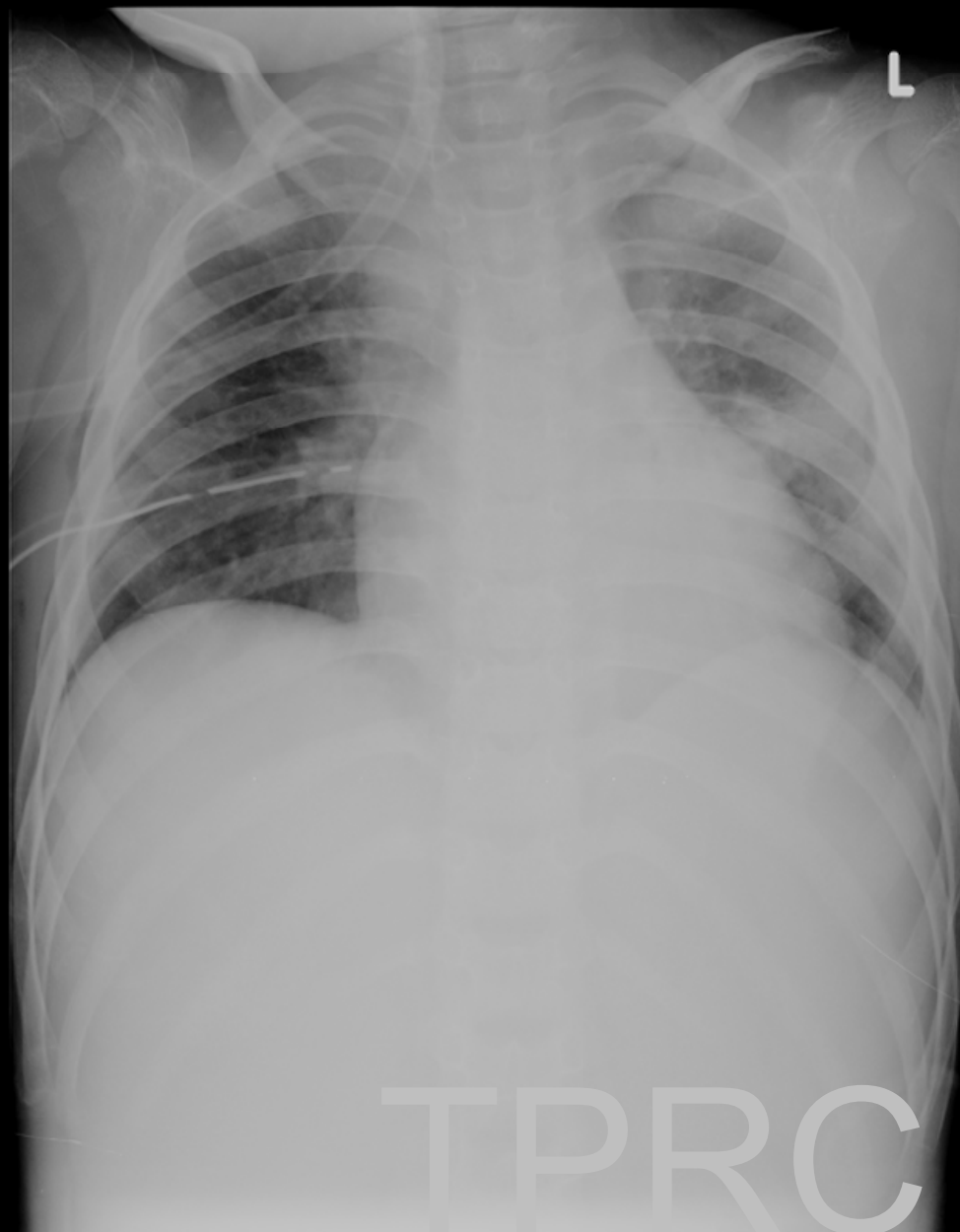

Problem list

- **Known case Acute Lymphatic Leukemia (first diagnosis 28 မေ ၁၉၇၆ 2552)**
- **Febrile neutropenia**
- **Invasive Pulmonary Aspergillosis**
- **Right Pneumothorax**
- **Hemoptysis**

Hospital course

26/5/09

- Intubation
- Chest & lung : decreased left breath sound
- Sedation : vecuronium, fentanyl, dormicum
- on ventilator
 - ▣ PC mode : PC 15 above PEEP 8 , RR 25, FiO_2 0.6
- Bronchoscope
- Consult CVT for Lobectomy

Bronchoscopy

- Necrotic tissue and destroyed 3rd generation airway at left lingula lobe
- Minimal bloody mucus secretion at superior segment of left upper lobe



Management

- **Operation time :** 5 hours
- **Procedure :**
 - left posterolateral thoracostomy ,5th ICS
 - LUL and superior segment of LLL lobectomy
- **Finding :**
 - Bleeding LUL and multiple subpleural necrotic area of both upper and lower lobes
- **Estimate blood loss :**
 - 500 ml ,bleed per left ICD 50 ml