

Interhospital conference



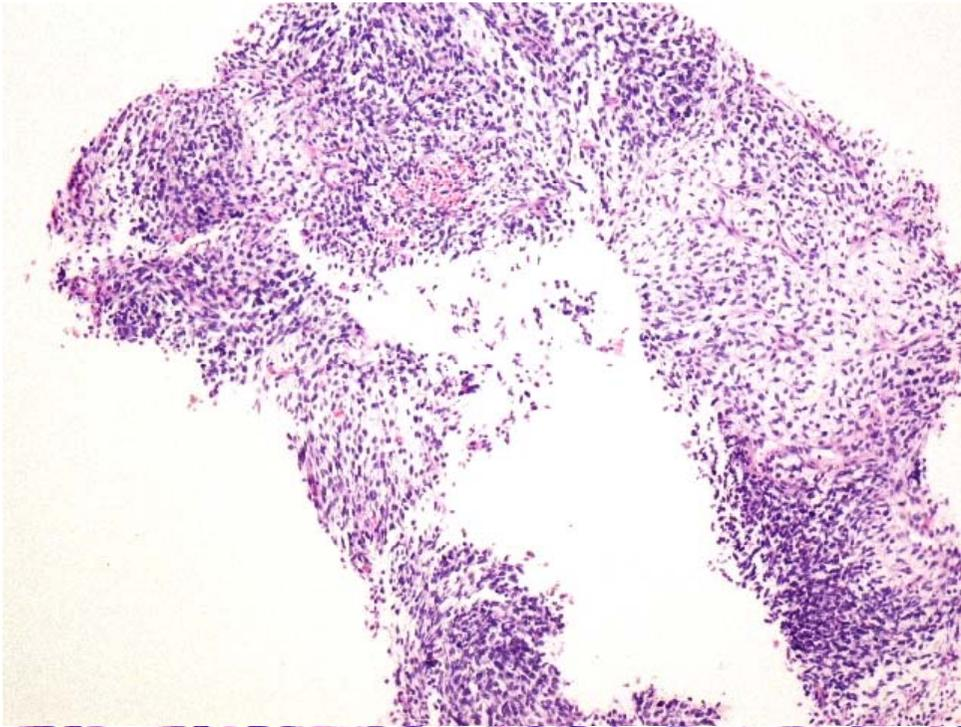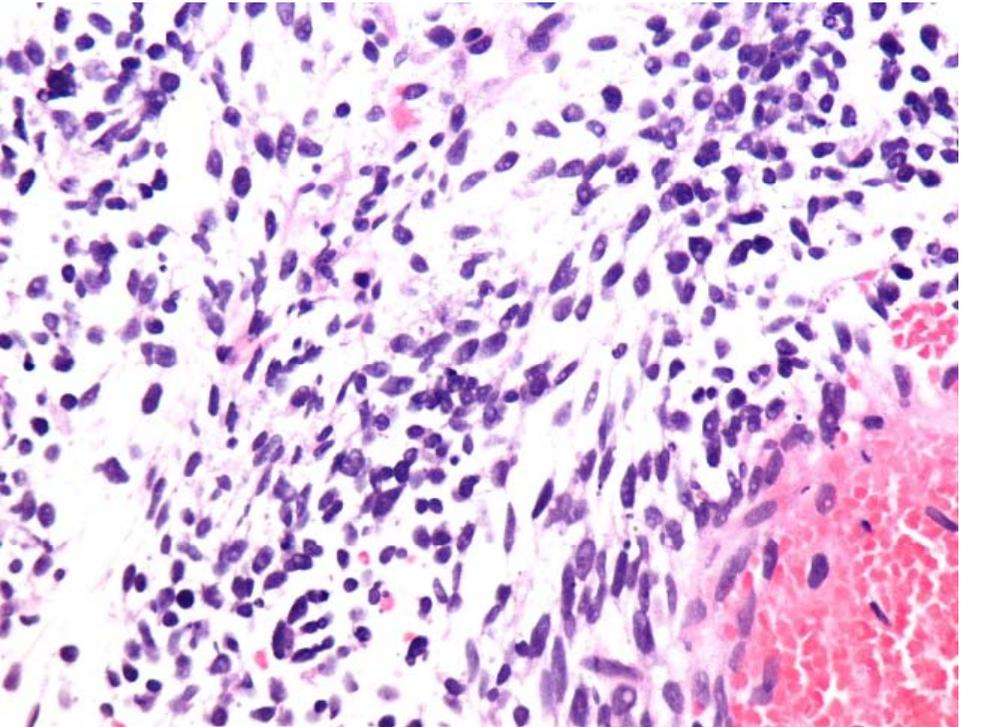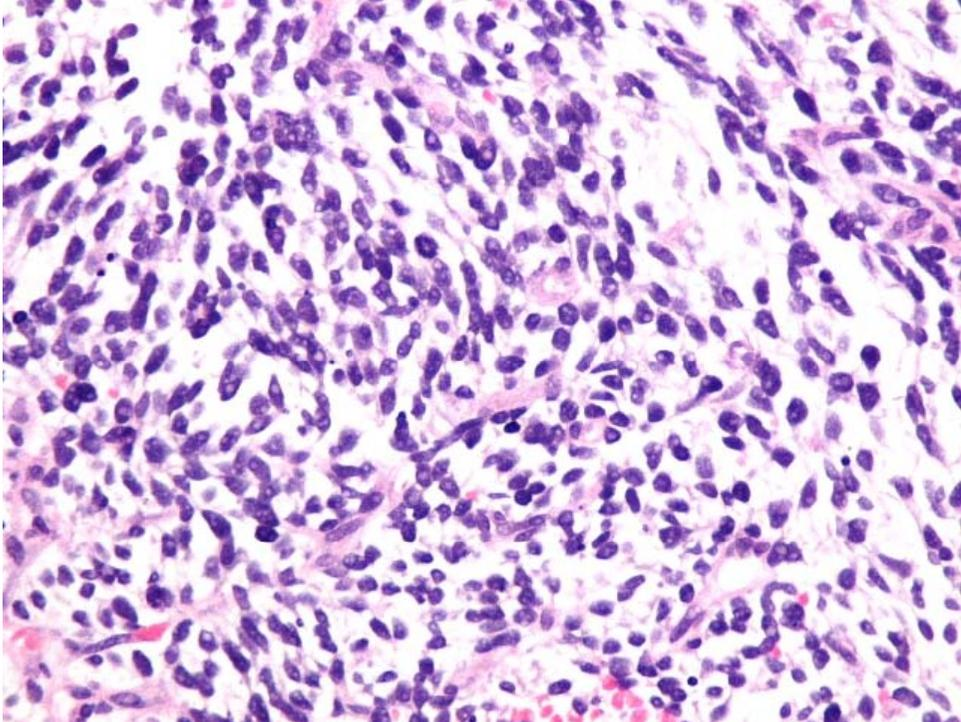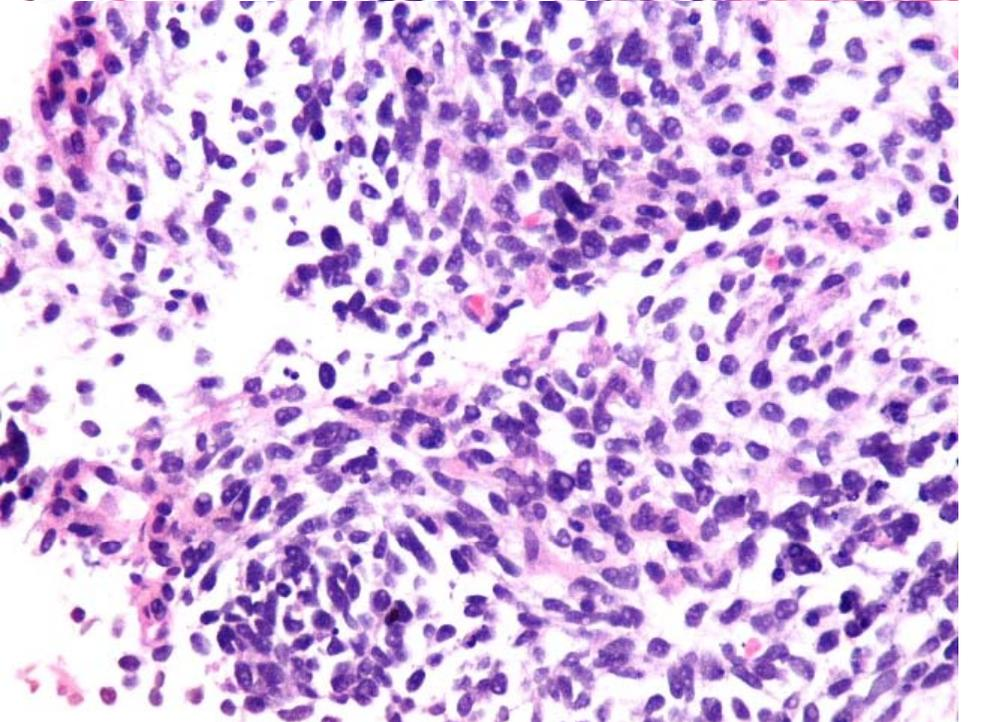

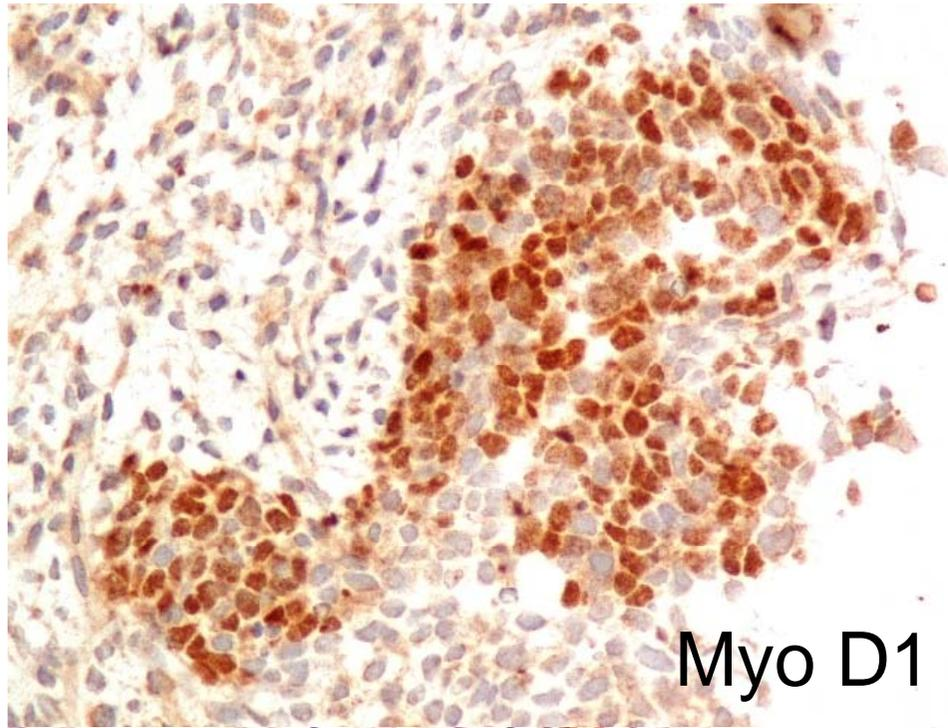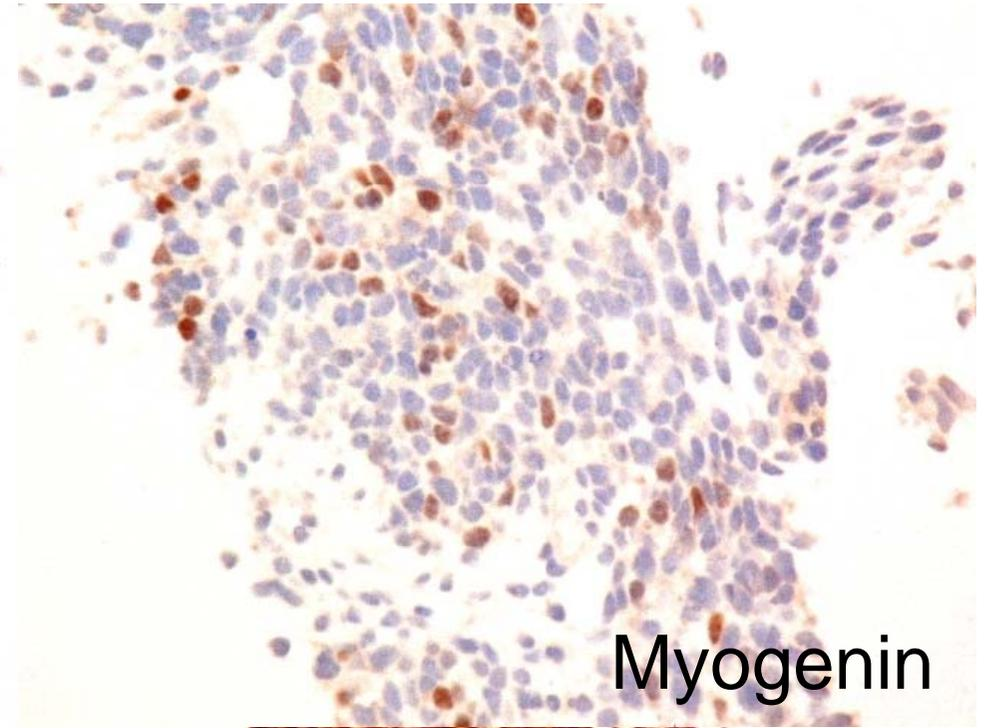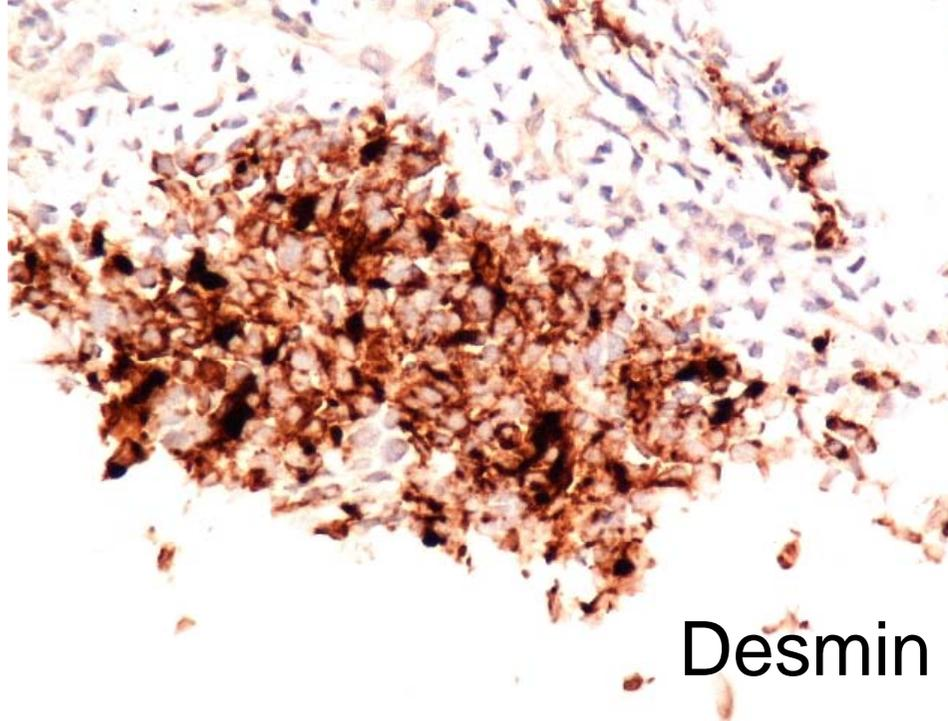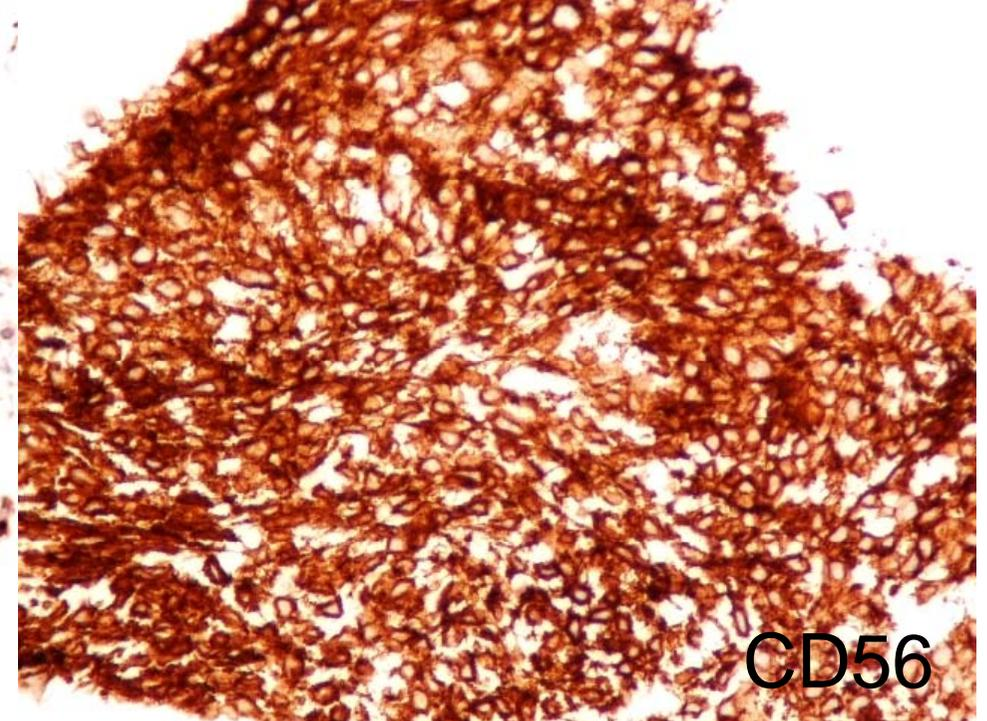

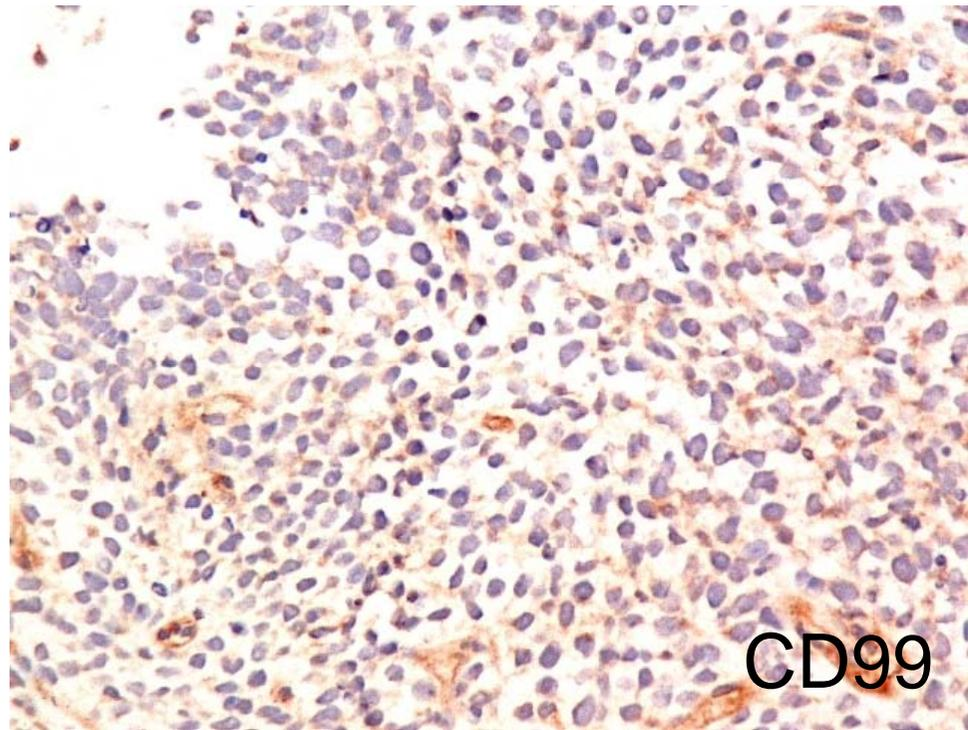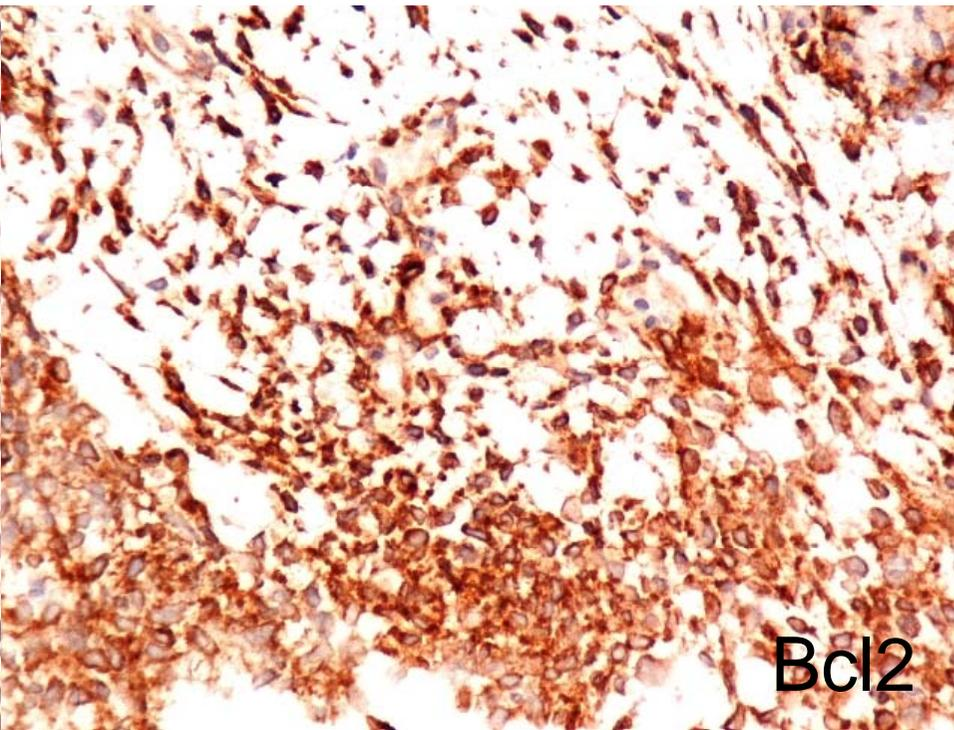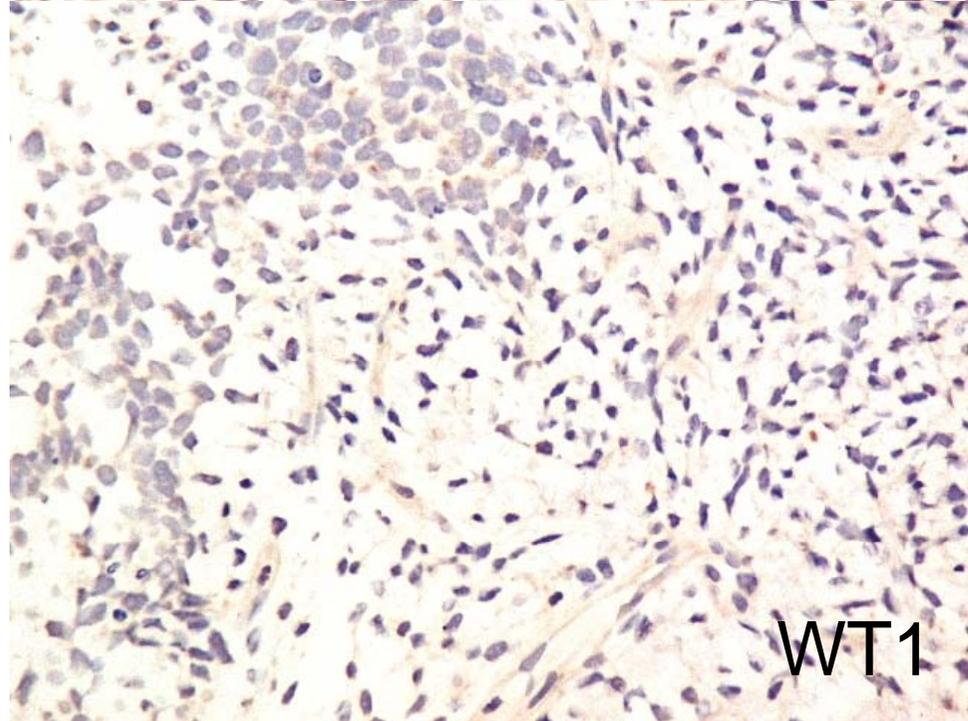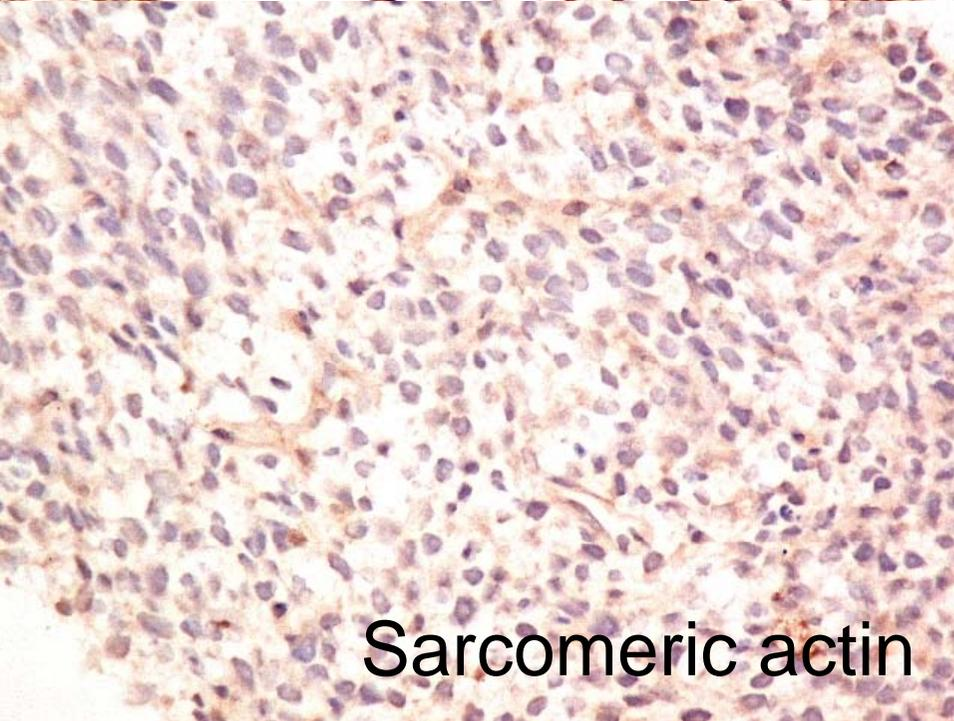

Tissue, labeled “Left lung”, core needle biopsy
- Embryonal rhabdomyosarcoma, high grade.



Lung, left lobe, pneumonectomy:

- Residual microscopic foci of malignant neoplasm (less than 1%), consistent with embryonal rhabdomyosarcoma.

